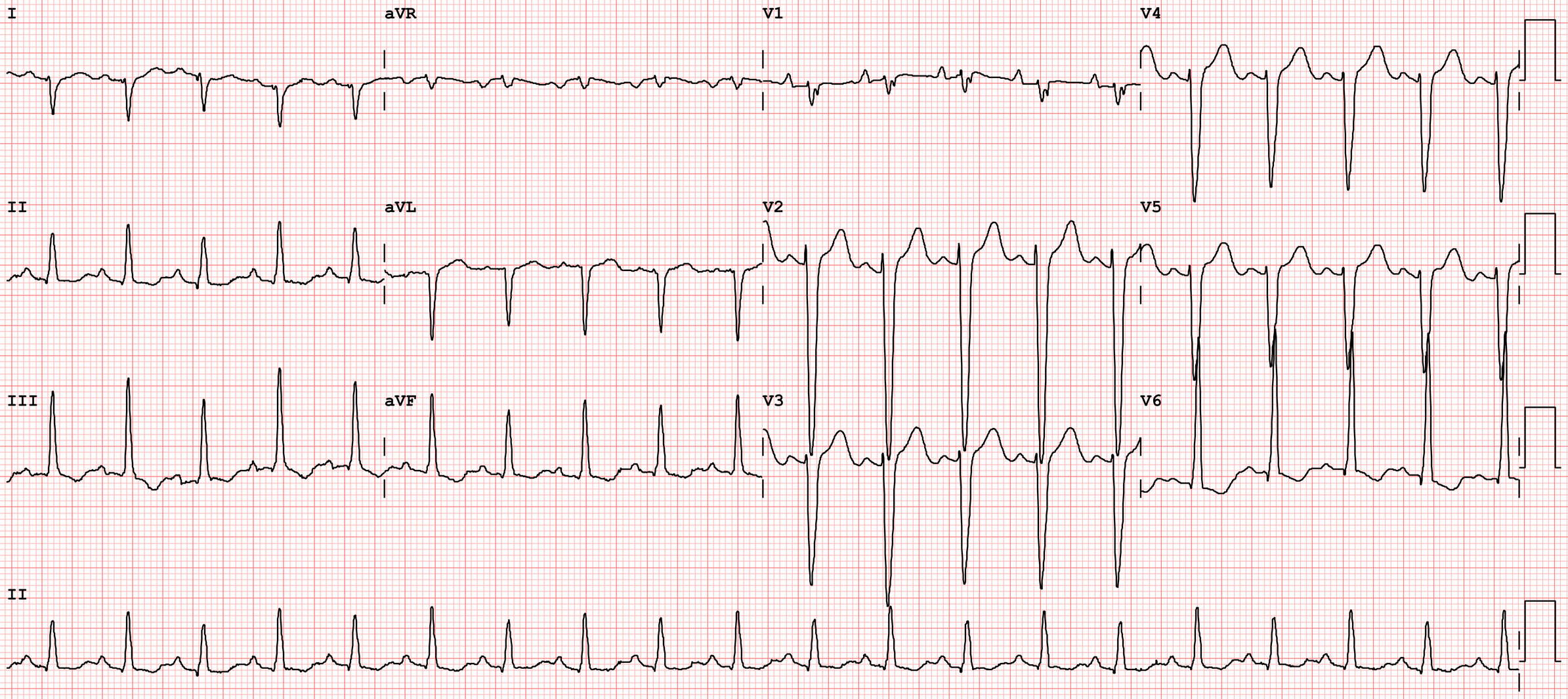
KANDIKONDA SREEJA 05/03/2021 11:26:16

14 Years Female SRINIVASA HEART CENTRE,HNK,WGL.

Rate	119	. ---------- PEDIATRIC ECG INTERPRETATION ----------
RR	504	. SINUS RHYTHM.....normal P axis, V-rate 60-119
PR	151	. CONSIDER RIGHT VENTRICULAR HYPERTROPHY.....deep S in V5
QRSD	107	. LEFT VENTRICULAR HYPERTROPHY.....extreme leftward forces
QT	312	. ST ELEV, PROB NORMAL VARIANT, ANTERIOR LEADS.....ST>0.15mV, V2-V5
QTcB	439	
QTcF	392	
--AXIS--		
P	44	
QRS	112	
T	-47	

- ABNORMAL ECG -

12 Lead; Standard Placement Unconfirmed Diagnosis



Device: Speed: 25 mm/sec Limb: 10 mm/mV Chest: 10.0 mm/mV F 60~ 0.15-150 Hz 100B CL P?